UC San Diego UC San Diego Previously Published Works

Title

Application of Differential Subsampling with Cartesian Ordering in Evaluating Left Ovarian Venous Reflux for Pretreatment Planning for Pelvic Venous Disorders.

Permalink

https://escholarship.org/uc/item/1zg564mj

Journal Diagnostics, 14(16)

ISSN 2075-4418

Authors

Ebrahimi, Sheida Siddiqui, Nawal Besser, Alexandra <u>et al.</u>

Publication Date 2024-08-10

DOI

10.3390/diagnostics14161737

Peer reviewed



Brief Report

Application of Differential Subsampling with Cartesian Ordering in Evaluating Left Ovarian Venous Reflux for Pretreatment Planning for Pelvic Venous Disorders

Sheida Ebrahimi ^{1,*}, Nawal Siddiqui ², Alexandra Besser ¹, Ana E. Rodriguez-Soto ¹, Hon Yu ¹, Christine Boone ¹, Albert Hsiao ¹, Anne C. Roberts ¹, Rupal Parikh ¹ and Rebecca Rakow-Penner ^{1,3,*}

- ¹ Department of Radiology, University of California San Diego, La Jolla, CA 92093, USA
- ² School of Medicine, University of California San Diego, La Jolla, CA 92093, USA
- ³ Department of Bioengineering, University of California San Diego, La Jolla, CA 92093, USA
- * Correspondence: shebrahimi@health.ucsd.edu (S.E.); rrakowpenner@health.ucsd.edu (R.R.-P.)

Abstract: The diagnosis of a common cause of chronic pelvic pain can be made by visualizing reflux in the ovarian veins. Fluoroscopic venography is the gold standard for diagnosing ovarian vein reflux, but it is an invasive technique that exposes patients to ionizing radiation. MRI, with its lack of ionizing radiation and capability of high-temporal and spatial-resolution vascular imaging, has the potential to provide similar diagnostic information. This retrospective report describes and assesses the utility of a dynamic contrast-enhanced MRI technique based on Differential Subsampling with Cartesian Ordering (DISCO)–MRI in 30 patients with chronic pelvic pain. Among the 14 patients who underwent both DISCO–MRI and fluoroscopic venograms, 11 (78.6%) exhibited concordant results, while 3 patients (21.4%) had discordant findings. These results suggest the potential of multiphasic contrast-enhanced DISCO–MRI as a non-invasive diagnostic tool for evaluating chronic pelvic pain.

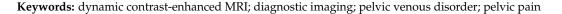

1. Introduction

Pelvic venous disorders demonstrate a range of symptoms, mainly due to both the reflux of the gonadal and internal iliac veins and the obstruction of the left renal and iliac veins. Multiple symptoms and various pathophysiological mechanisms may present concurrently. For instance, primary ovarian vein reflux, compression of the left common iliac vein, or compression of the left renal vein can all contribute to chronic pelvic pain, which is one of the clinical presentations of pelvic venous disorders [1].

Chronic pelvic pain is a common condition among women, with an estimated prevalence between 5.7 and 26.6% [2,3]. Pelvic venous disorders are an often overlooked and difficult-to-diagnose cause of chronic pelvic pain. Symptoms can be characterized by dull, achy pelvic pain, often unilateral or bilateral, associated with activity and time of day, and possibly associated pain with intercourse that persists for more than 6 months without an identifiable cause [3]. May–Thurner, nutcracker, and pelvic congestion syndromes exhibit overlapping symptoms, and it is recommended that these historical terms no longer be used [4].

Since ovarian vein reflux and dilated ovarian and para-uterine veins can be observed in asymptomatic patients, standard imaging, such as ultrasound or computed tomography, alone is insufficient to diagnose pelvic venous disorders [3]. Therefore, clinical correlation and advanced imaging techniques are helpful for accurate diagnosis in this patient group. Ovarian vein diameter is a poor predictor of ovarian vein reflux. Fluoroscopic venography has been used for imaging workups prior to interventional management [5,6]. However, non-invasive imaging plays an important role in characterization. Ovarian vein reflux can be treated with image-guided intervention and is often evaluated with MRI prior to



Citation: Ebrahimi, S.; Siddiqui, N.; Besser, A.; Rodriguez-Soto, A.E.; Yu, H.; Boone, C.; Hsiao, A.; Roberts, A.C.; Parikh, R.; Rakow-Penner, R. Application of Differential Subsampling with Cartesian Ordering in Evaluating Left Ovarian Venous Reflux for Pretreatment Planning for Pelvic Venous Disorders. *Diagnostics* 2024, 14, 1737. https://doi.org/ 10.3390/diagnostics14161737

Academic Editor: Radoslaw Maksym

Received: 9 July 2024 Revised: 31 July 2024 Accepted: 1 August 2024 Published: 10 August 2024



Copyright: © 2024 by the authors. Licensee MDPI, Basel, Switzerland. This article is an open access article distributed under the terms and conditions of the Creative Commons Attribution (CC BY) license (https:// creativecommons.org/licenses/by/ 4.0/). treatment. Identification of pelvic venous disorders allows for procedure planning for minimally invasive embolization \pm sclerotherapy in the setting of ovarian vein reflux, stent placement in the setting of left common iliac vein compression, and possibly surgical management in the setting of left renal vein compression [7].

Ovarian vein reflux can be suggested by reflux on time-resolved MRIs or fluoroscopic venograms, but not necessarily both. These imaging findings may be seen incidentally in asymptomatic patients. High-temporal resolution dynamic time-resolved MR angiography (TR-MRA) is a valuable addition for the evaluation of ovarian vein reflux. TR-MRA has been demonstrated as an accurate method for the evaluation of ovarian venous reflux [7,8]. However, it lacks the spatial resolution available with newer MRI techniques. DISCO (Differential Subsampling with Cartesian Ordering) is a dynamic contrast-enhanced MRI technique that allows for both high temporal and spatial resolution [9].

The technique has shown utility in liver imaging, particularly in hepatocellular carcinoma and hypervascular metastasis [9]. In this study, DISCO was used to evaluate ovarian venous reflux. The overarching goal is to provide a recommended MRI protocol that may aid in pre-procedural planning when the radiologist can prospectively see reflux on a non-invasive study prior to interventional embolization.

2. Materials and Methods

2.1. Patients

A retrospective evaluation was performed on studies from August 2016 to December 2021 with the following criteria: abdominopelvic magnetic resonance imaging in female patients with indications including concern for chronic pelvic pain and pelvic congestion syndrome. It is important to note that 'pelvic congestion syndrome' is an outdated term, recently renamed pelvic venous disorders, but is part of our historical database. The DISCO sequence is part of our standard protocol for the evaluation of pelvic venous disorders. A waiver of consent was granted from the Institutional Review Board for this retrospective study. A total of 30 female patients met the criteria. The mean patient age was 42.16 (range 27–66) years, and the mean patient parity was 1.86 (range 0–5). A total of 14 of these patients underwent fluoroscopic venography.

Left ovarian vein reflux is more common than on the right, presents earlier than on the right, is easier to evaluate in a shorter period of time, and, thus, was the focus of our study. Anatomical differences largely account for this, including the larger diameter of the left ovarian vein compared to the right and the direct drainage of the right into the inferior vena cava [10]. Right venous reflux is considered a potential consequence of left ovarian vein trunk overload and a possible left-to-right vascular shunt mechanism [11]. By focusing our study on the left ovarian vein, we were able to capture pelvic venous reflux most efficiently.

2.2. MRI Acquisition

Patients were evaluated with MRI for ovarian vein reflux with multiphasic dynamic contrast-enhanced MRI (gadobutrol at a rate of 2 mL/s) using DISCO–MRI at 3T (GE, Waukesha, WI, USA) using a 32-channel body array receiving coil. The DISCO–MRI protocol (Table 1) emphasized temporal resolution and spatial resolution with the following protocol: 18 phases, repetition time/echo time= 3.6/1.67 ms, field of view of 38×25 cm, slice thickness of 2.8 mm, 226 slices, flip angle of 12° , acceleration of 1.8 phase \times 2.5 slice for a total effective acceleration of 4.5, matrix 192×160 , and BW = ± 167 kHz. The time per phase was 3.2 s (range from 3.11 to 3.58 s), leading to a total DISCO sequence time of 63 s (range from 61 to 70 s). In addition, conventional imaging was performed, including coronal and axial T2 weighted single-shot fast-spin echo (SSFSE) imaging, sagittal and oblique axial T2 weighted FSE, and post-contrast in-phase and out-phase imaging.

Parameter	
Field Strength	3.0 T
Total number of phases	18
Echo time (TE)	1.67 ms
Repetition time (TR)	3.61 ms
Field of view	$38 imes25~\mathrm{cm}$
Flip Angle	12°
Number of slices	226
Slice Thickness	2.8 mm
Temporal Resolution	3.2 s
Acceleration	1.8 imes 2.5 phase $ imes$ slice
Matrix	192×160
Bandwidth	$\pm 167~\mathrm{kHz}$

Table 1. Protocol	guidance for I	DISCO seq	juence for p	pelvic venous	disorders.

In the evaluation of ovarian vein reflux, the radiologists with 5 years of post-fellowship experience (blinded to fluoroscopy results) determined if the patient had left ovarian vein reflux by evaluating the post-processed DISCO images using maximum intensity projection (MIP) algorithms in a coronal reformat and determined whether the left ovarian vein filled retrogradely before the filling of the common iliac vein [11]. Each study was evaluated for (1) the presence or absence of ovarian vein dilation or reflux, and if reflux was present, (2) the phase in which the reflux was observed. Cohen's Kappa analysis measured the level of agreement between DISCO–MRI and fluoroscopic venograms.

3. Results

Out of the initial 30 patients who were imaged with DISCO sequences due to concern for pelvic venous syndrome in the clinical record, 16 patients were excluded from analysis (Figure 1). Among the 30 patients, 14 were further evaluated for ovarian vein reflux and underwent the appropriate MRI sequences with DISCO and fluoroscopic venograms. Of these 14 patients, 11 patients had concordant results between the MRI and venogram, and 3 patients had discordant results. In seven of the concordant cases, left ovarian vein reflux was observed prior to filling of the iliac veins with DISCO imaging as well as on the venogram. Among these cases, three showed concurrent left iliac vein compression, and an additional three showed concurrent left renal vein compression. In contrast, four of the concordant cases did not demonstrate left ovarian vein reflux on either DISCO imaging or the venogram. In two of these four cases, left renal compression was noted. The three discordant cases all demonstrated ovarian vein reflux on the venogram but not DISCO imaging. Among these cases, two showed left retroaortic renal compression, and one exhibited left iliac vein compression. Imaging from representative patients is shown in Figures 2–4. Cohen's Kappa demonstrated moderate agreement between DISCO–MRI and the venogram, with $\kappa = 0.57$ (95% CI = 0.18, 0.96). Of the seven patients with ovarian reflux detected with DISCO imaging, the average phase of initial reflux detection was phase 7 (range: 5 to 9 phases, 21 to 34 s).

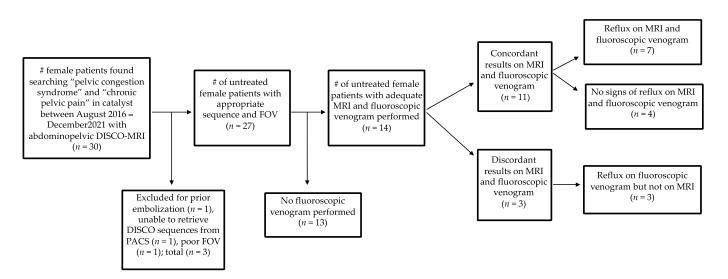

Figure 1. Flow diagram of patients included in the study. DISCO (Differential Subsampling with Cartesian Ordering). # number.

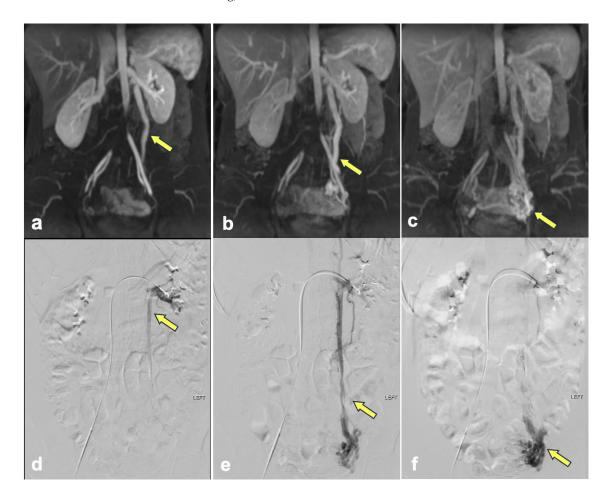

Figure 2. The panels show representative images from a 36-year-old female patient with left ovarian vein reflux. DISCO–MRI phase 7 (**a**), phase 12 (**b**), and phase 18 (**c**) show retrograde flow of contrast medium from the left renal vein to the left ovarian vein (arrows). Left renal fluoroscopic venography (**d**–**f**) shows the dilated left ovarian vein and left para-uterine veins (arrows).

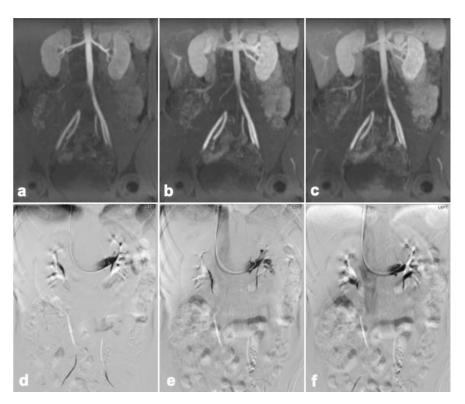

Figure 3. A 33-year-old female patient with no signs of reflux on both DISCO–MRI (**a**–**c**) and fluoro-scopic venography (**d**–**f**). (**a**) DISCO–MRI phase 7, (**b**) phase 12, and (**c**) phase 18.

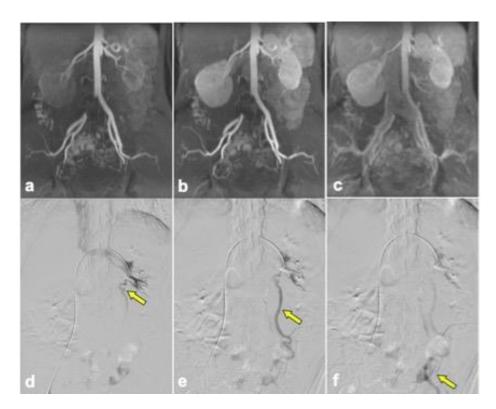

Figure 4. DISCO–MRI of a 43-year-old female with left ovarian vein reflux did not reveal any evidence of left ovarian vein reflux during different phases (**a**–**c**), in contrast to retrograde flow seen in fluoroscopic venography (arrows in **d**–**f**). Drainage up the left ovarian vein on the MRI is not observed, but venous filling in the pelvis without reflux is seen by this expected time point. (**a**) Phase 6, (**b**) phase 8, (**c**) and phase 18.

4. Discussion

Pelvic venous disorders are often overlooked as a cause of chronic pelvic pain in women, even though these disorders may contribute to approximately 30% of chronic pelvic pain cases [12,13]. Accurate detection of pelvic vein insufficiency can sometimes be challenging due to anatomical variations and nonspecific symptoms. Imaging is helpful in assessing chronic pelvic pain originating from a pelvic venous disorder. Fluoroscopic venography is considered the most reliable method for diagnosing pelvic venous disorders due to its evaluation of venous hemodynamics during provocative maneuvers such as Valsalva and table tilting. Because of its invasive nature, the procedural resources required, and the potential for exposure to ionizing radiation, it is primarily recommended for patients with strong indications of pelvic venous disorders following non-invasive imaging [5,12]. Reliable, non-invasive imaging methods are needed for the preliminary evaluation of pelvic venous disorders and treatment planning. Transabdominal or transvaginal duplex ultrasound is commonly used for the first-line evaluation of pelvic venous disorders due to its widespread availability and affordability. However, the effectiveness of these techniques can vary based on the technologist's skill and the patient's body type. On the other hand, single-phase contrast-enhanced MRI and CT scans are suboptimal for assessing retrograde flow in the ovarian or internal iliac veins, as a continuous dynamic component is helpful in the diagnosis.

Time-resolved MR angiography is a dynamic examination modality that can be used for evaluating pelvic veins and surgical planning by providing information about the direction of venous flow. Dilated ovarian and pelvic veins are best visualized during the venous phase on contrast-enhanced T1-weighted images [14]. Traditionally, these techniques are four-phase techniques with an arterial, late arterial, venous, and late venous. In a study by Yang et al., time-resolved four-phase MR angiography compared to fluoroscopic venography showed specificity, sensitivity, and accuracy of 67%, 100%, and 79% vs. 75%, 100%, and 84%, respectively [8]. According to Attia et al., the sensitivity, specificity, and accuracy of a four-phase TR-MRV for detecting ovarian vein reflux were 87%, 80%, and 84%, respectively, while for internal iliac vein reflux, these values were 75%, 53%, and 72%. For pelvic venous plexus reflux, they were 92%, 69%, and 64% [15]. Traditional TR-MRA/MRV depends on only four phases. Catching a dynamic diagnosis like reflux during one of these specific four phases can be limiting. This is where applying a technique like DISCO-MRI can be helpful. DISCO–MRI is able to quickly sample multiple phases through arterial and venous acquisition (16 phases in this study), with shorter intervals between phases. This allows the exam to more likely catch the optimal phase where reflux may be visualized. Additionally, relatively high-resolution anatomic imaging is collected, which helps to isolate the vessels of interest.

This is a proof-of-concept study of the utility of DISCO-MRI in evaluating pelvic venous disorders. While this study is limited to a small cohort of patients, our data suggest that DISCO–MRI may be a valuable non-invasive tool to assist in diagnosing this condition. This study would benefit from a prospective study with both DISCO-MRI and fluoroscopic venography in a larger group of patients with chronic pelvic pain. One limitation for several patients was the inability to visualize either reflux or normal drainage of ovarian veins. The average scan time was 63 s. Extending the scan time to 90 s may be helpful in capturing variations in patients' drainage times, as there is some variation in our patient population. Additionally, MRI is performed supine, while fluoroscopic venography can be performed with a slight table tilt simulating a semi-upright position, which is more concordant with physiologic conditions to elicit ovarian vein reflux [16]. Imaging modalities that allow accurate evaluation of anatomical variations and blood flow dynamics in the ovarian veins help to achieve successful treatment. DISCO–MRI can be used as a non-invasive initial workup for pelvic pain before fluoroscopic venography. Future studies will include evaluations with longer dynamic scan times as well as patients with diverse pelvic venous disorders. DISCO-MRI may help with better planning for the treatment of ovarian vein reflux rather than relying on fluoroscopy alone.

The current study demonstrates that time-resolved DISCO–MRI has the potential to be a non-invasive method for evaluating ovarian vein reflux. The current gold standard is fluoroscopy, and having a reliable technique, such as DISCO–MRI, may help plan for procedures and decrease unnecessary diagnostic fluoroscopic evaluations.

Author Contributions: Conceptualization, R.R.-P., A.H., A.C.R. and R.P.; methodology, R.R.-P., A.H., A.B., A.E.R.-S. and N.S.; formal analysis, S.E. and A.B.; data curation, S.E., N.S., A.B. and C.B.; validation, R.R.-P., A.H., A.C.R. and R.P.; resources, S.E., N.S., A.B., A.E.R.-S. and C.B.; writing—original draft preparation, S.E. and N.S.; writing—review and editing, R.R.-P., S.E., N.S., A.B., H.Y., A.E.R.-S., C.B. and R.P.; visualization, S.E. and A.B.; supervision, R.R.-P.; project administration, S.E.; funding acquisition, R.R.-P. All authors have read and agreed to the published version of the manuscript.

Funding: This research was funded by the Society for Interventional Radiology resident research award, Society for Interventional Radiology resident research award, and Society of Interventional Oncology IO Essentials Scholarship, and its article processing charges (APCs) were funded by discretionary fund.

Institutional Review Board Statement: Permission was granted by the Institutional Review Board at UC San Diego IRB #191826 (24 Nov 2019).

Informed Consent Statement: Patient consent was waived due to the retrospective nature of the study, ensuring all patient data were anonymized and confidentiality was maintained.

Data Availability Statement: All data relevant to this study are contained within the manuscript. No additional data beyond those presented in the manuscript can be provided.

Conflicts of Interest: S.E., N.S., A.B., A.E.R.-S., H.Y., and C.B. declare no conflicts of interest. R.R.-P. received research funding from GE Healthcare and has received a speaker honorarium from Efficiency Learning Systems (2022) and Educational Symposia (2022). She has stock options at Cortech Labs and Curemetrix and has been involved as a consultant at Human Longevity Inc. and Curemetrix. She serves on the scientific advisory board for Imagine Scientific (as well as on an SBIR grant). She has also received honoraria from Bayer. A.H. received research funding from GE Healthcare, Bracco, and Bayer. A.R. serves as chair of a DSMB for a study on venous stents. R.P. received payment for expert testimony from Penumbra Inc. The funders had no role in the design, collection, analysis, writing, or decision to publish the results of this study.

References

- Meissner, M.H.; Khilnani, N.M.; Labropoulos, N.; Gasparis, A.P.; Gibson, K.; Greiner, M.; Learman, L.A.; Atashroo, D.; Lurie, F.; Passman, M.A.; et al. The Symptoms-Varices-Pathophysiology classification of pelvic venous disorders: A report of the American Vein & Lymphatic Society International Working Group on Pelvic Venous Disorders. *J. Vasc. Surg. Venous Lymphat. Disord.* 2021, 9, 568–584. [CrossRef] [PubMed]
- 2. Ahangari, A. Prevalence of chronic pelvic pain among women: An updated review. Pain Physician 2014, 17, E141–E147. [CrossRef]
- 3. Chronic Pelvic Pain: ACOG Practice Bulletin, Number 218. Obstet. Gynecol. 2020, 135, e98–e109. [CrossRef] [PubMed]
- Khilnani, N.M.; Meissner, M.H.; Learman, L.A.; Gibson, K.D.; Daniels, J.P.; Winokur, R.S.; Marvel, R.P.; Machan, L.; Venbrux, A.C.; Tu, F.F.; et al. Research Priorities in Pelvic Venous Disorders in Women: Recommendations from a Multidisciplinary Research Consensus Panel. J. Vasc. Interv. Radiol. 2019, 30, 781–789. [CrossRef] [PubMed]
- Steenbeek, M.P.; van der Vleuten, C.J.M.; Schultze Kool, L.J.; Nieboer, T.E. Noninvasive diagnostic tools for pelvic congestion syndrome: A systematic review. Acta Obstet. Gynecol. Scand. 2018, 97, 776–786. [CrossRef]
- Ganeshan, A.; Upponi, S.; Hon, L.Q.; Uthappa, M.C.; Warakaulle, D.R.; Uberoi, R. Chronic pelvic pain due to pelvic congestion syndrome: The role of diagnostic and interventional radiology. *Cardiovasc. Interv. Radiol.* 2007, 30, 1105–1111. [CrossRef] [PubMed]
- Bookwalter, C.A.; VanBuren, W.M.; Neisen, M.J.; Bjarnason, H. Imaging Appearance and Nonsurgical Management of Pelvic Venous Congestion Syndrome. *Radiographics* 2019, 39, 596–608. [CrossRef] [PubMed]
- Yang, D.M.; Kim, H.C.; Nam, D.H.; Jahng, G.H.; Huh, C.Y.; Lim, J.W. Time-resolved MR angiography for detecting and grading ovarian venous reflux: Comparison with conventional venography. *Br. J. Radiol.* 2012, *85*, e117–e122. [CrossRef] [PubMed]
- Saranathan, M.; Rettmann, D.W.; Hargreaves, B.A.; Clarke, S.E.; Vasanawala, S.S. DIfferential Subsampling with Cartesian Ordering (DISCO): A high spatio-temporal resolution Dixon imaging sequence for multiphasic contrast enhanced abdominal imaging. J. Magn. Reson. Imaging 2012, 35, 1484–1492. [CrossRef]

- Ghosh, A.; Chaudhury, S. A cadaveric study of ovarian veins: Variations, measurements and clinical significance. *Anat. Cell Biol.* 2019, 52, 385–389. [CrossRef] [PubMed]
- Szary, C.; Wilczko, J.; Zawadzki, M.; Grzela, T. Hemodynamic and Radiological Classification of Ovarian Veins System Insufficiency. J. Clin. Med. 2021, 10, 646. [CrossRef] [PubMed]
- 12. Bałabuszek, K.; Toborek, M.; Pietura, R. Comprehensive overview of the venous disorder known as pelvic congestion syndrome. *Ann. Med.* **2022**, *54*, 22–36. [CrossRef] [PubMed]
- 13. Corrêa, M.P.; Bianchini, L.; Saleh, J.N.; Noel, R.S.; Bajerski, J.C. Pelvic congestion syndrome and embolization of pelvic varicose veins. *J. Vasc. Bras.* 2019, *18*, e20190061. [CrossRef]
- 14. Knuttinen, M.G.; Xie, K.; Jani, A.; Palumbo, A.; Carrillo, T.; Mar, W. Pelvic Venous Insufficiency: Imaging Diagnosis, Treatment Approaches, and Therapeutic Issues. *Am. J. Roentgenol.* **2015**, *204*, 448–458. [CrossRef]
- 15. Attia, N.M.; Sayed, M.A.; Galal Mohamed, H.E.; AbdelAleem, M.A. The role of MR venography with time-resolved imaging in diagnosis of pelvic congestion syndrome. *Egypt. J. Radiol. Nucl. Med.* **2022**, *53*, 19. [CrossRef]
- Chennur, V.S.; Nzekwu, E.V.; Bhayana, D.; Raber, E.L.; Wong, J.K. MR venography using time-resolved imaging in interventional management of pelvic venous insufficiency. *Abdom. Radiol.* 2019, 44, 2301–2307. [CrossRef] [PubMed]

Disclaimer/Publisher's Note: The statements, opinions and data contained in all publications are solely those of the individual author(s) and contributor(s) and not of MDPI and/or the editor(s). MDPI and/or the editor(s) disclaim responsibility for any injury to people or property resulting from any ideas, methods, instructions or products referred to in the content.